



## Implication of expression of MMR proteins and clinicopathological characteristics in gastric cancer

Renu Verma<sup>1</sup>, Puja Sakhuja<sup>2</sup>, Ritu Srivastava<sup>2</sup>, Prakash Chand Sharma<sup>1</sup>

Cite this article: Verma R, Sakhuja P, Srivastava R, Sharma PC et al: Implication of expression of MMR proteins and clinicopathological characteristics in gastric cancer. Asia-Pac J Oncol 2020; 1: 61-67. <https://doi.org/10.32948/ajo.2020.12.30>

### Abstract

**Introduction** Microsatellite instability (MSI), referred to as variations at microsatellite loci, at mismatch repair (MMR) genes leads to the formation of an aberrant MMR system that fails to rectify errors occurring during DNA replication. MMR deficiency can be assessed by immunohistochemical analysis of the expression of mismatch repair proteins in the target tissues.

**Methods** We investigated the expression of four key MMR proteins (MLH1, MSH2, MSH6, and PMS2) in formalin-fixed paraffin-embedded (FFPE) tumor and normal tissues obtained from thirty gastric cancer (GC) patients. The association of clinicopathological features with MMR status was also analyzed.

**Results** A total of 12 (40%) GC patients exhibited loss of expression of MMR proteins, including loss of MLH1 and PMS2 in 3 cases and loss of MSH2 and MSH6 in 4 cases. Univariate analysis showed an association of loss of MMR protein expression with moderately differentiated GC. However, there was no statistically significant association between loss of MMR protein expression with gender, tumor location, depth of invasion, lymph node metastasis, WHO classification, lympho-vascular invasion, and infection with *H. pylori*.

**Conclusion** Our results implicate the role of mismatch repair proteins in gastric tumorigenesis. The MMR protein status is an important aspect of tumorigenesis and can be prescribed for the screening of GC.

**Key words** Mismatch repair proteins, immunohistochemistry, gastric cancer, *H. pylori*

1. University School of Biotechnology, Guru Gobind Singh Indraprastha University, New Delhi, India.

2. Department of Pathology, Govind Ballabh Pant Hospital, New Delhi, India.

Correspondence: Prakash C. Sharma (University School of Biotechnology, Guru Gobind Singh Indraprastha University Dwarka, Sec 16C, New Delhi 110078, India ; E-mail: [prof.pcs Sharma@gmail.com](mailto:prof.pcs Sharma@gmail.com)).

## Introduction

Gastric cancer (GC) is the fifth most common malignancy in the world and the third leading cause of cancer-related deaths [1, 2]. In India, GC is the fifth most common cancer in men, sixth most common in women [3] and the second leading cause of cancer-related mortality [4]. A multitude of factors has been found associated with the onset and progression of GC, including gender, age, infection with *Helicobacter pylori* and Epstein-Barr Virus (EBV), dietary habits, smoking, consumption of alcohol, and red meat [5]. Diagnosis of gastric cancer at an early stage is problematic as it remains asymptomatic till advanced stages. Therefore, screening of the disease at an early stage has always been an objective of GC management.

Microsatellites, popularly known as Simple Sequence Repeats (SSRs), are short iterations of 1-6 base long units. Instability at microsatellite locus is caused by loss of mismatch repair machinery, replication errors, or polymerase slippage. Over the last two decades, Microsatellite Instability (MSI) has been investigated widely for its implication in different cancers. In 1997, a panel of five microsatellite markers consisting of two mononucleotide repeats (BAT25 and BAT26) and three dinucleotide repeats (D2S123, D5S346, and D17S250) was recommended by the National Cancer Institute for the evaluation of Lynch syndrome [6]. MSI accounts for 22% of the tumors and has been classified as one of the subgroups of gastric cancers by TCGA [7]. Mismatch repair genes rectify mistakes that occur in the genome by DNA exonuclease proof-reading ability. Mutations in these genes hamper

the correction work in the genome, which leads to the increase in mutation rate and contributes towards oncogenesis. Instability in these genes affects cancer initiation and progression by changing their expression [8]. The major proteins involved in the DNA mismatch repair mechanism are MLH1, MSH2, MSH6, and PMS2 [9, 10]. MSI has earlier been reported in various cancers like colorectal, endometrial, ovarian, and gastric cancer [11-13].

Loss of MMR protein expression has been recorded in up to 30% of GC cases [14-18]. In the present study, we have reported the expression of four mismatch repair proteins, MLH1, MSH2, MSH6, and PMS2 in GC using an immunohistochemical staining procedure in Indian population along with the association of clinical parameters of GC patients with loss of expression of mismatch repair proteins.

## Materials and methods

### Sample collection

Tumor and adjacent normal tissue samples from thirty GC patients were included in the study. All tissue samples were pathologically examined, and the diagnosis of gastric cancer was confirmed in the department of pathology, Govind Ballabh Pant Hospital, New Delhi. Written consent was taken from all the participants. The clinical parameters of all patients were recorded.

### Immunohistochemistry

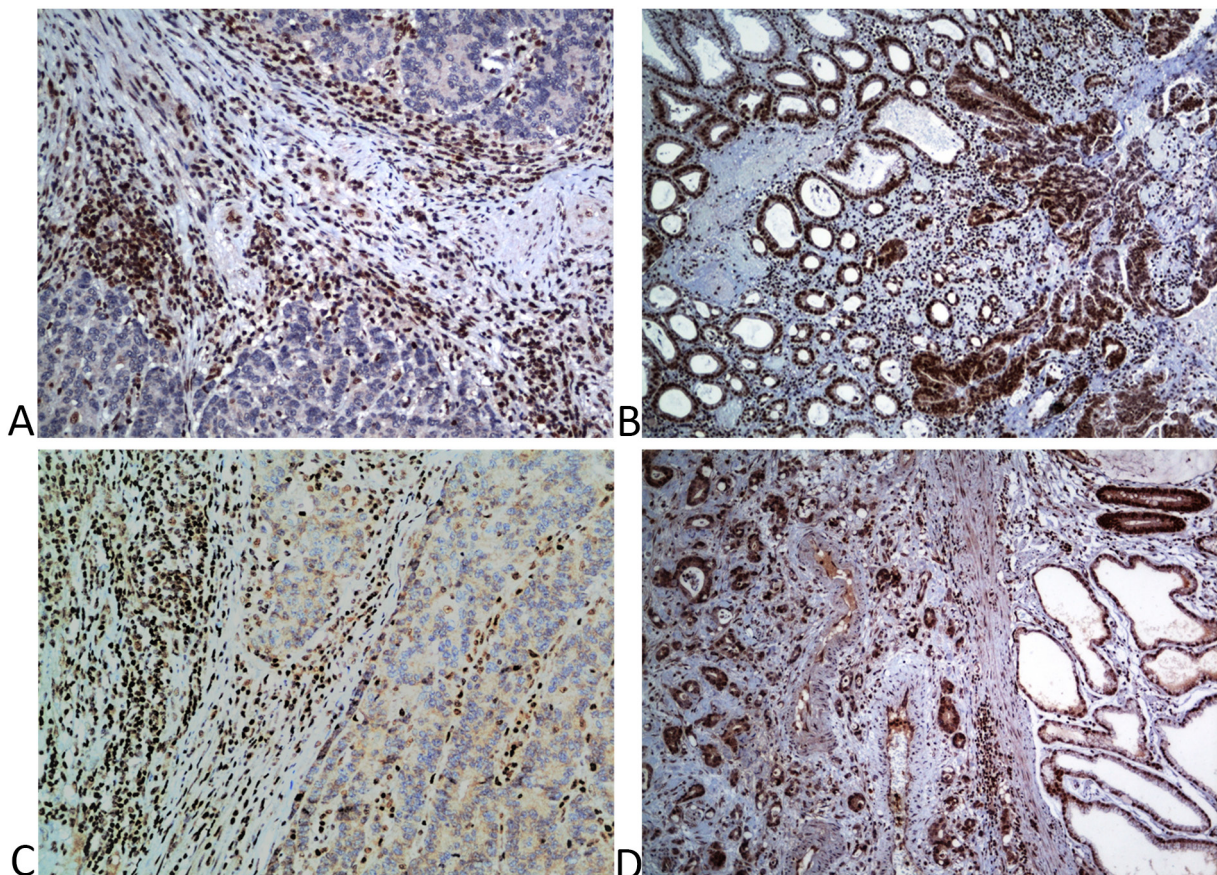

**Figure 1.** Immunohistochemical staining for the detection of mismatch repair (MMR) proteins in gastric cancer (GC) (a) Loss of nuclear expression of MLH1 (DAB; x20); (b) Intact nuclear expression of MLH1 (DAB; x10); (c) Loss of nuclear expression of PMS2 with adjacent mucosa as control (DAB; x40); (d) Intact nuclear expression of PMS2 (DAB; x10).



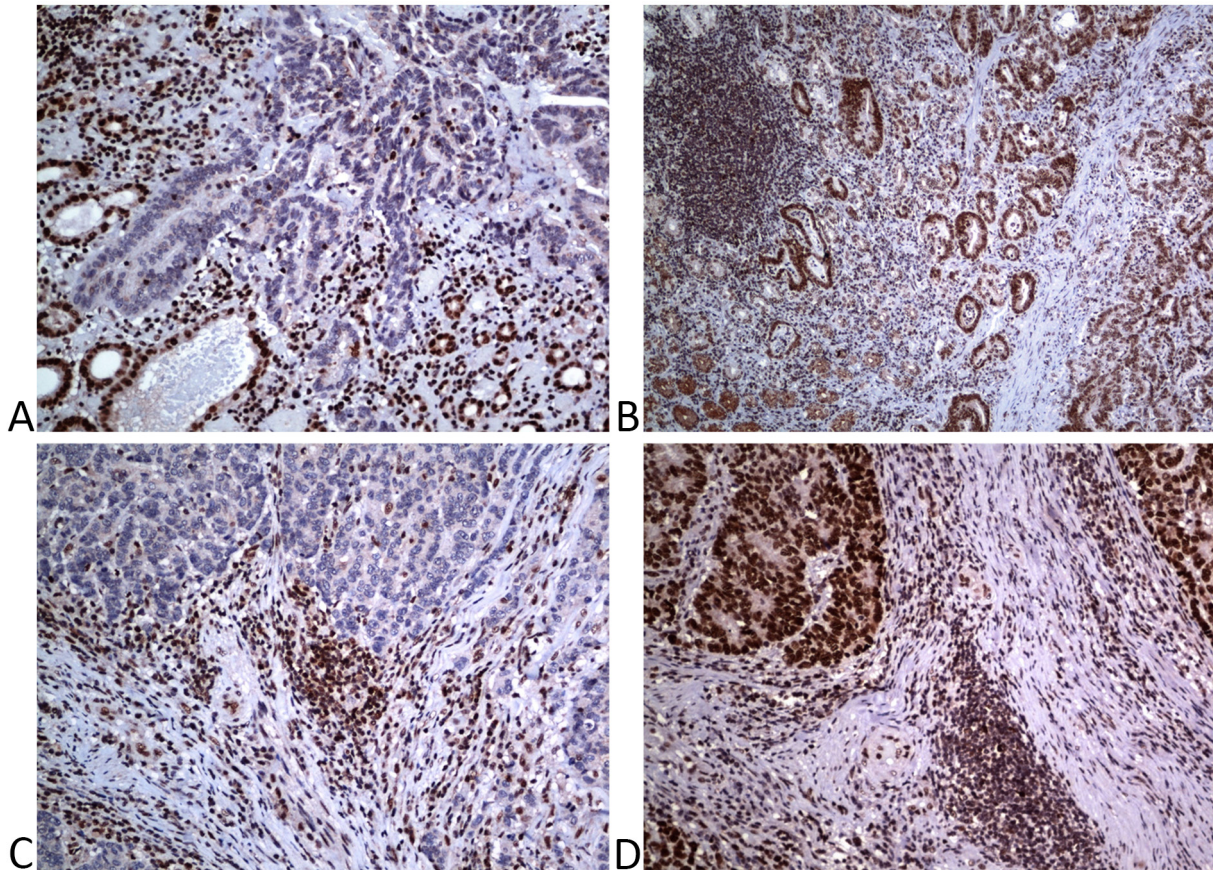

**Figure 2.** Immunohistochemical staining for the detection of mismatch repair proteins (a) Loss of nuclear expression of MSH2 (DAB; x20); (b) Intact nuclear expression of MSH2 (DAB; x10); (c) Loss of nuclear expression of MSH6 with adjacent normal mucosa (DAB; x20); (d) Intact nuclear expression of MSH6 (DAB; x20).

Thirty paraffin-embedded sections (2  $\mu$ m) of histologically confirmed gastric cancer along with normal tissues were obtained on poly L-lysine coated blocks. Briefly, the tissue sections were deparaffinized at 60°C for 20 min and rehydrated twice with xylene and thrice with acetone for 5 min each. Antigen retrieval was carried out with Tris-EDTA buffer at 98°C for 20 min, followed by 3X TBS wash for 2 min each. The tissue sections were incubated with H<sub>2</sub>O<sub>2</sub> for 20 min followed by 3X TBS wash for 2 min each. Later, protein block was added, and the tissue slides were incubated overnight with 1:100 diluted mouse monoclonal anti-MLH1 antibody (Thermo Scientific, USA), 1:10 diluted mouse monoclonal anti-MSH2 antibody (Thermo Scientific, USA), ready to use rabbit monoclonal anti-MSH6 antibody (DAKO, USA) and ready to use rabbit monoclonal anti-PMS2 antibody (DAKO, USA) of human origin at 4°C.

The next day, the slides were washed 3X with TBS saline for 2-3 min each and coated with primary antibody amplifier Quanto (Thermo Scientific, USA) for 15 min. Again, 3X wash was given with TBS for 2 min each. Then, a secondary antibody (HRP polymer Quanto, Thermo Scientific, USA) was added for 1 h, followed by 3X washing with TBS for 2 min. The color was developed using DAB as a chromogen for 10 min. Finally, the slides were washed with distilled water and mounted with DPX. GC tissue sections not treated with anti-MLH1, anti-MSH2, anti-MSH6, and anti-PMS2 were used as negative controls. MLH1, MSH2, MSH6, and PMS2 protein expression were counted as positive if epithelial cells showed immunopositivity in the nucleus. The slides were independently screened by two pathologists.

#### Statistical analysis

Data recorded were statistically analyzed by using the Statistical Program for Social Sciences (SPSS) version 25.0 (SPSS Inc., Chicago, IL, USA). The association between clinicopathological parameters of GC patients and MMR protein expression was analyzed by student t-test or  $\chi^2$  test. A  $p \leq 0.05$  was considered a criterion for statistical significance.

#### Results

##### Immunohistochemistry

Out of 30, in total, 12 (40%) GC patients exhibited the loss of expression of one or more MMR proteins investigated in the present study. Representative immunohistochemical sections of all the four proteins with loss and intact expression are shown in **Figure 1** (MLH1 and PMS2) & **Figure 2** (MSH2 and MSH6). Briefly, 16.7% loss of expression was observed in MLH1, MSH2, and PMS2, while MSH6 showed a loss in 30% cases. All the observed combinations of loss of expression are given in **Table 1**.

We analyzed clinicopathological features associated with MSI tumor phenotypes. There was no difference in MMR-positive and MMR-negative GC patients with respect to age ( $59.28 \pm 12.65$ ,  $62.58 \pm 9.5$ ,  $p = 0.067$ ). All MMR negative gastric cancer patients were 60 years old and above except two patients. Only one female patient was present in the group who was MMR negative. Out of twelve, nine MMR negative tumors were located in the cardia, fundus, and body. The depth of invasion, according



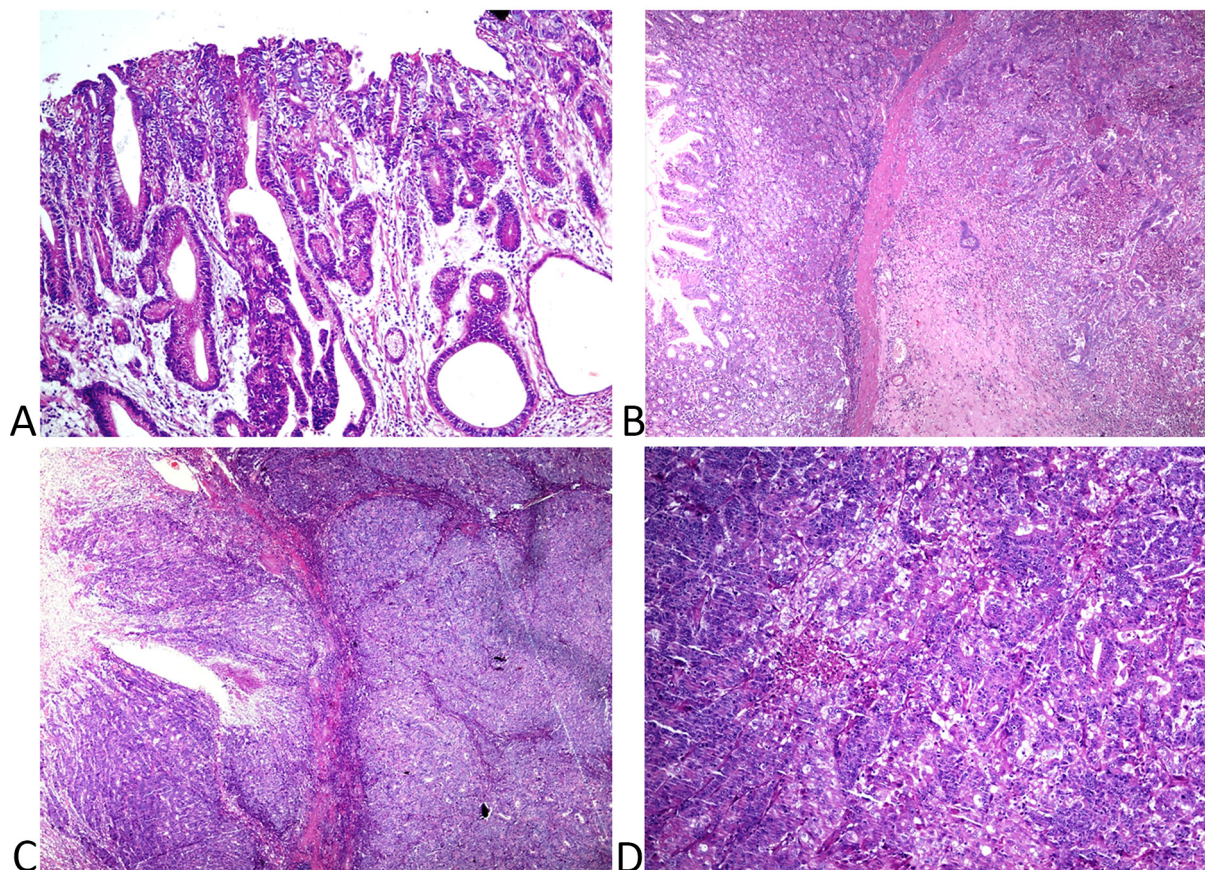

**Figure 3.** Haematoxylin and Eosin (H&E) stained photomicrograph showing histology of tumor tissues (a) well-differentiated adenocarcinoma of stomach showing the presence of tumor-infiltrating lymphocytes (Magnification x400) (b) H&E stained photomicrograph showing moderately differentiated adenocarcinoma of stomach showing the presence of tumor-infiltrating lymphocytes (Magnification x200) (c, d) H&E stained photomicrograph showing poorly cohesive adenocarcinoma of stomach and presence of tumor-infiltrating lymphocytes (Magnification x200 and x400, respectively).

to TNM classification, was T1 for one case and T2 for another, seven cases of T3, and three cases of T4 in MSI tumors. Lymph node metastasis was seen in 75% of MMR negative tumors. There was no metastatic tumor in the group studied for MMR protein

expression. One tumor was well-differentiated; nine tumors were moderately differentiated, while two were poorly differentiated. Haematoxylin and eosin-stained sections of well-differentiated, moderately differentiated, and poorly differentiated tumors are represented in **Figure 3**. Lymphocytic invasion was present in nine MMR negative tumors. One case of papillary, 4 cases of tubular, 4 cases of poorly cohesive adenocarcinomas were categorized histologically by WHO classification. One MMR negative case showed positive *H. pylori* infection (**Figure 4**). Univariate analysis for association of clinicopathological features and MMR protein expression is summarized in **Table 2**.

Loss of MMR expression exhibited predominant association with moderately differentiated type in the histology of GC. However, gender, tumor location, depth of invasion, lymph node metastasis, WHO classification, lympho-vascular invasion, and *H. pylori* infection were not associated with negative MMR protein immunohistochemical expression.

### Discussion

The expression of proteins implicated in mismatch repair mechanism has always been an area of interest for cancer researchers. MSI in MMR proteins has been unveiled in various studies from different regions of the world, shedding light on the expressional analysis of MMR proteins including four major proteins- MLH1, MSH2, MSH6, and PMS2 [17-20]. Microsatellite

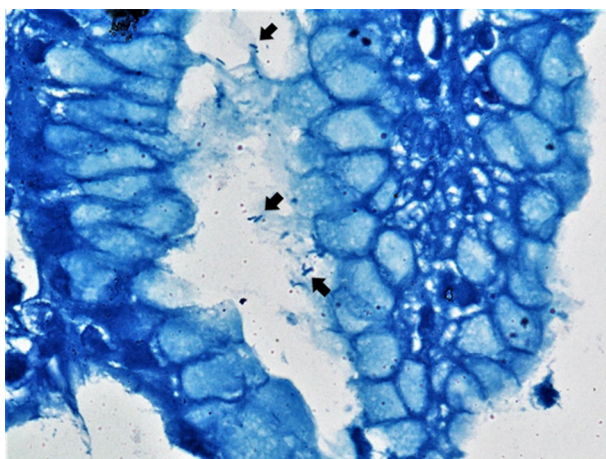

**Figure 4.** Giemsa staining of gastric tumor tissue section showing infection with *Helicobacter pylori*.

**Table 1. Expression of MMR proteins (MLH1, MSH2, MSH6 and PMS2) in 30 GC patients.**

MSI status	No. of patient (%)
MSS	18 (60.0)
MSI	12 (40.0)
Loss of MLH1	5 (16.7)
Loss of MSH2	5 (16.7)
Loss of MSH6	9 (30.0)
Loss of PMS2	5 (16.7)
Loss of MLH1 and MSH2	1 (3.3)
Loss of MLH1 and MSH6	3 (10.0)
Loss of MLH1 and PMS2	3 (10.0)
Loss of MSH2 and MSH6	4 (13.3)
Loss of MSH2 and PMS2	1 (3.3)
Loss of MSH6 and PMS2	2 (6.7)
Loss of MLH, MSH2, MSH6	1 (3.3)
Loss of MSH2, MSH6, PMS2	1 (3.3)
Loss of MSH6, PMS2, MLH1	1 (3.3)
Loss of PMS2, MLH1, MSH2	0 (0)

MSS: Microsatellite stable; MSI: Microsatellite instability; MLH1: Human MutL homolog 1; MSH2: Human MutS homolog 2; MSH6 : Human MutS homolog 6; PMS2: PMS1 homolog 2; GC: gastric cancer; MMR: mismatch repair.

instability panel of five markers given by Bethesda has been found associated with expression MMR protein (MLH1 and PMS2) in 88% cases, indicating a strong correlation between MMR protein expression and underlying genetic mutation at microsatellite loci [19]. Up to 100% concordance between genetic testing at microsatellite loci by PCR and MMR protein expression has been reported in other studies also [6, 21, 22].

The work presented here explored the prevalence of loss of MMR proteins in gastric cancer. The percentage (40%) of patients who revealed the loss of one or more MMR proteins is relatively high as compared to other studies demonstrating varying degree (5.6%-30%) of defective MMR expression all over the world in GC [15, 16, 18, 22]. This observation suggests demographic and genetic factors prevailing in human populations contribute towards these variations. We have analyzed loss of expression in 5 cases (16.7%) in MLH1, MSH2, and PMS2 and 9 cases (30%) in MSH6. PMS2 forms a heterodimer with MLH1 only while MLH1 binds with other MMR proteins. Therefore, loss of MLH1 expression leads to loss of PMS2 expression. Similarly, MSH2 and MSH6 form a heterodimer, and loss of MSH2 expression leads to loss of MSH6 expression. Out of all the cases of MMR protein loss, 25% showed loss of MLH1 and PMS2; 33.33% showed loss of MSH2 and MSH6; 16.7% showed isolated loss of PMS2, and 8.3% showed loss of MSH6. Our study contradicted the observation found in most of the related studies that loss of MLH1-PMS2 is prevalent over MSH2-MSH6 loss [18, 23, 24]. Also, previous studies have

suggested the predominance in the loss of expression of MLH1 protein over MSH2 protein [15, 17, 25]. However, we observed comparable cases of loss of both MLH1 and MSH2 protein. The loss of MSH6 was found to be present in 75% of MMR negative cases, indicating the significance of the protein among MMR negative GC. One of our earlier reports on gastric cancer also suggested MSH6 gene as an important target for microsatellite instability. This study reinforces the role of MSH6 in the occurrence of gastric cancer [26]. Correlation between different clinical features and loss of MMR protein expression in GC has been analyzed. In gastric cancer, various clinicopathological features, including old age, gender, histological type, intestinal type, advanced lymph node stage, tubular and papillary WHO classification, have been found associated with MMR protein deficiency [17-20]. In our study, we found an association of MMR loss with the moderately differentiated type of histological tissue, which was concordant to another study in GC [20]. Univariate analysis showed that there was no statistically significant association with other selected clinical features in this study.

Out of the twelve cases of negative MMR, ten were of age 60 years or older; eleven were males; nine were located in the upper and middle region of the stomach. Depth of invasion and lymph nodes were on the higher stage in the majority of cases with MMR negative expression. Lymphovascular invasion was seen in 75% of the cases. Only one out of the 5 cases with *H. pylori* was found to be MMR negative which is different from the findings stating that



**Table 2. Univariate analysis of clinicopathological characteristics and MMR protein expression in GC.**

Variable		Total	MMR positive	MMR negative	p-value
Age	<60	11	9 (81.8)	2 (18.2)	0.067
	≥60	19	9 (47.4)	10 (52.6)	
Gender	Male	29	18 (62)	11 (38)	0.227
	Female	1	0 (0)	1 (100)	
Tumor Location	Upper and middle	17	8 (47.1)	9 (52.9)	0.105
	Lower	13	10 (76.9)	3 (23.1)	
Depth of invasion	T1	2	1 (50)	1 (50)	0.775
	T2, T3, T4	28	17 (60.7)	11 (39.3)	
Lymph node metastasis	N0	9	6 (66.7)	3 (33.3)	0.64
	N1, N2, N3	21	12 (57.2)	9 (42.8)	
Histology	Well and Moderately differentiated	15	5 (33.3)	10 (66.7)	0.002
	Poorly differentiated	15	13 (86.7)	2 (13.3)	
	Papillary + Tubular	7	2 (28.6)	5 (71.4)	
WHO Classification	Poorly cohesive	16	12 (75)	4 (25)	0.117
	Others	7	4 (57.2)	3 (42.8)	
Lymphovascular invasion	Present	19	10 (52.6)	9 (47.4)	0.295
	Absent	11	8 (72.7)	3 (27.3)	
H. pylori infection	Present	5	4 (80)	1 (20)	0.334
	Absent	25	14 (56)	11 (44)	

Helicobacter pylori modulate the MMR expression in ~88% of the GC patients [27-29]. This decline in the outcome may be due to the small population size.

To the best of our knowledge, this is the first study reporting expression of MMR proteins in GC in the Indian population. Our results suggest that expression of MMR plays a crucial role in gastric tumorigenesis as the incidence of loss was quite high in the study, which emphasizes the screening of these proteins to be used as a routine procedure. The loss of expression of MSH6 has been found in three-fourth of patients with MMR negative status in the population studied. The moderately differentiated tumor tissues could be used for better prognosis. This study targeted a small population of GC patients emphasizing the role of screening MMR proteins in India, which needs to be explored in large population size to envisage the prognosis. Our results indicate that MMR expression plays a crucial role in the tumorigenesis of patients diagnosed with gastric cancer.

#### Ethics approval and consent to participate

Ethical clearance was obtained from Maulana Azad Medical College, New Delhi.

#### Funding

The analysis and interpretation of the manuscript was supported by "CAMS Innovation Fund for Medical Sciences (CIFMS)" and "Platform Improvement of Clinical Trial Capability" (2020-I2M-2-007).

#### Author contributions

RV designed the study and carried out the sample procurement, immunohistochemical analysis, and prepared the first draft of the manuscript. PS and RS participated in the screening analysis and microphotographs. PCS coordinated the study and finalized the manuscript. All authors read and approved the final manuscript.

#### Competing interests

All authors disclose no competing interests.

## References

- Bray F, Ferlay J, Soerjomataram I, Siegel RL, Torre LA, Jemal A. Global cancer statistics 2018: GLOBOCAN estimates of incidence and mortality worldwide for 36 cancers in 185 countries. *CA Cancer J Clin* 2018; <https://doi.org/10.3322/caac.21492>. Epub ahead of print.
- De Vita F, Di Martino N, Fabozzi A, Laterza MM, Ventriglia J, Savastano B, Petrillo A, Gambardella V, Sforza V, Marano L et al. Clinical management of advanced gastric cancer: the role of new molecular drugs. *World J Gastroenterol* 2014; 20(40): 14537-14558.
- Dikshit R, Gupta PC, Ramasundarahettige C, Gajalakshmi V, Aleksandrowicz L, Badwe R, Kumar R, Roy S, Suraweera W, Bray F et al. Cancer mortality in India: a nationally representative survey. *Lancet* 2012; 379(9828): 1807-1816.
- Kalyani R, Das S, Kumar ML. Pattern of cancer in adolescent and young adults--a ten year study in India. *Asian Pac J Cancer Prev* 2010; 11(3): 655-659.
- Cheng XJ, Lin JC, Tu SP. Etiology and Prevention of Gastric Cancer. *Gastrointest Tumors* 2016; 3(1): 25-36.
- Boland CR, Thibodeau SN, Hamilton SR, Sidransky D, Eshleman JR, Burt RW, Meltzer SJ, Rodriguez-Bigas MA, Fodde R, Ranzani GN et al. A National Cancer Institute Workshop on Microsatellite Instability for cancer detection and familial predisposition: development of international criteria for the determination of microsatellite instability in colorectal cancer. *Cancer Res* 1998; 58(22): 5248-5257.
- Cancer Genome Atlas Research N. Comprehensive molecular characterization of gastric adenocarcinoma. *Nature* 2014; 513(7517): 202-209.
- Ohmiya N, Matsumoto S, Yamamoto H, Baranovskaya S, Malkhosyan SR, Perucho M. Germline and somatic mutations in hMSH6 and hMSH3 in gastrointestinal cancers of the microsatellite mutator phenotype. *Gene* 2001; 272(1-2): 301-313.
- Shin JS, Tut TG, Yang T, Lee CS. Radiotherapy response in microsatellite instability related rectal cancer. *Korean J Pathol* 2013; 47(1): 1-8.
- Arends MJ. Pathways of colorectal carcinogenesis. *Appl Immunohistochem Mol Morphol* 2013; 21(2): 97-102.
- Risinger JI, Berchuck A, Kohler MF, Watson P, Lynch HT, Boyd J. Genetic instability of microsatellites in endometrial carcinoma. *Cancer Res* 1993; 53(21): 5100-5103.
- Strickler JG, Zheng J, Shu Q, Burgart LJ, Alberts SR, Shibata D. p53 mutations and microsatellite instability in sporadic gastric cancer: when guardians fail. *Cancer Res* 1994; 54(17): 4750-4755.
- Murphy MA, Wentzensen N. Frequency of mismatch repair deficiency in ovarian cancer: a systematic review This article is a US Government work and, as such, is in the public domain of the United States of America. *Int J Cancer* 2011; 129(8): 1914-1922.
- Kim JY, Shin NR, Kim A, Lee HJ, Park WY, Kim JY, Lee CH, Huh GY, Park DY. Microsatellite instability status in gastric cancer: a reappraisal of its clinical significance and relationship with mucin phenotypes. *Korean J Pathol* 2013; 47(1): 28-35.
- Ribeiro UJ, Jorge UM, Safatle-Ribeiro AV, Yagi OK, Scapulatempo C, Perez RO, Corbett CE, Alves VA, Zilberstein B, Gama-Rodrigues J. Clinicopathologic and immunohistochemistry characterization of synchronous multiple primary gastric adenocarcinoma. *J Gastrointest Surg* 2007; 11(3): 233-239.
- Warneke VS, Behrens HM, Haag J, Balschun K, Boger C, Becker T, Ebert MP, Lordick F, Rocken C. Prognostic and putative predictive biomarkers of gastric cancer for personalized medicine. *Diagn Mol Pathol* 2013; 22(3): 127-137.
- Lee HJ, Jang YJ, Lee EJ, Kim JH, Park SS, Park SH, Kim CS, Mok YJ. The significance of mismatch repair genes in gastric cancer. *J Cancer Res Ther* 2013; 9(1): 80-83.
- Karpinska-Kaczmarczyk K, Lewandowska M, Lawniczak M, Bialek A, Urasinska E. Expression of Mismatch Repair Proteins in Early and Advanced Gastric Cancer in Poland. *Med Sci Monit* 2016; 22: 2886-2892.
- Mathiak M, Warneke VS, Behrens HM, Haag J, Boger C, Kruger S, Rocken C. Clinicopathologic Characteristics of Microsatellite Instable Gastric Carcinomas Revisited: Urgent Need for Standardization. *Appl Immunohistochem Mol Morphol* 2017; 25(1): 12-24.
- Bae YS, Kim H, Noh SH, Kim H. Usefulness of Immunohistochemistry for Microsatellite Instability Screening in Gastric Cancer. *Gut Liver* 2015; 9(5): 629-635.
- Seo HM, Chang YS, Joo SH, Kim YW, Park YK, Hong SW, Lee SH. Clinicopathologic characteristics and outcomes of gastric cancers with the MSI-H phenotype. *J Surg Oncol* 2009; 99(3): 143-147.
- Hayashi T, Arai M, Ueno M, Kinoshita H, Tada Y, Koizumi K, Miki Y, Yamaguchi T, Kato Y, Utsunomiya J et al. Frequency of immunohistochemical loss of mismatch repair protein in double primary cancers of the colorectum and stomach in Japan. *Dis Colon Rectum* 2006; 49(10 Suppl): S23-29.
- Kaur G, Masoud A, Raihan N, Radzi M, Khamizar W, Kam LS. Mismatch repair genes expression defects & association with clinicopathological characteristics in colorectal carcinoma. *Indian J Med Res* 2011; 134: 186-192.
- Yuan L, Chi Y, Chen W, Chen X, Wei P, Sheng W, Zhou X, Shi D. Immunohistochemistry and microsatellite instability analysis in molecular subtyping of colorectal carcinoma based on mismatch repair competency. *Int J Clin Exp Med* 2015; 8(11): 20988-21000.
- Choi JS, Kim MA, Lee HE, Lee HS, Kim WH. Mucinous gastric carcinomas: clinicopathologic and molecular analyses. *Cancer* 2009; 115(15): 3581-3590.
- Verma R, Agarwal AK, Sakhuja P, Sharma PC. Microsatellite instability in mismatch repair and tumor suppressor genes and their expression profiling provide important targets for the development of biomarkers in gastric cancer. *Gene* 2019; 710: 48-58.
- Santos JC, Brianti MT, Almeida VR, Ortega MM, Fischer W, Haas R, Matheu A, Ribeiro ML. Helicobacter pylori infection modulates the expression of miRNAs associated with DNA mismatch repair pathway. *Mol Carcinog* 2017; 56(4): 1372-1379.
- Park DI, Park SH, Kim SH, Kim JW, Cho YK, Kim HJ, Sohn CI, Jeon WK, Kim BI, Cho EY et al. Effect of Helicobacter pylori infection on the expression of DNA mismatch repair protein. *Helicobacter* 2005; 10(3): 179-184.
- Kim JJ, Tao H, Carloni E, Leung WK, Graham DY, Sepulveda AR. Helicobacter pylori impairs DNA mismatch repair in gastric epithelial cells. *Gastroenterology* 2002; 123(2): 542-553.